TIBIA (MEDIAL MALLEOLUS)

POSTERIOR TIBIAL TENDON



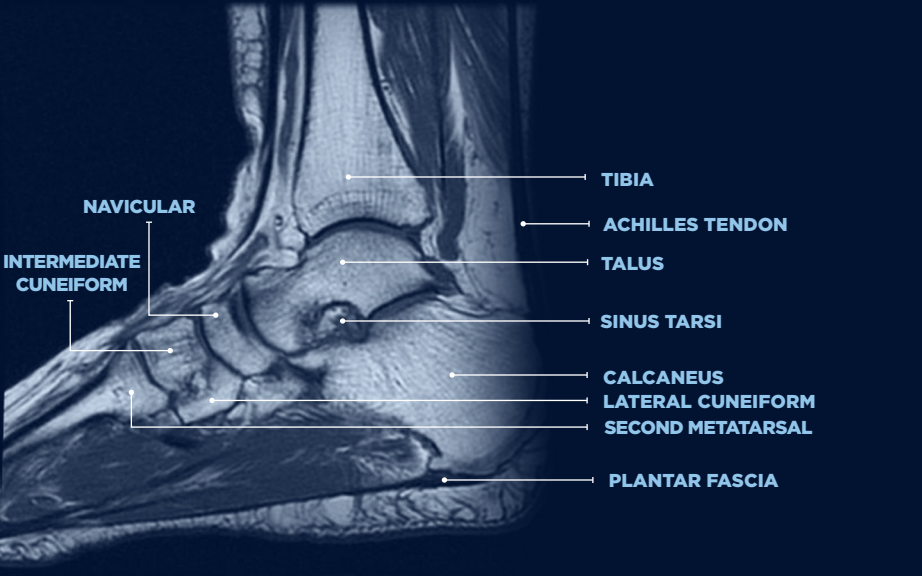

NAVICULAR

**INTERMEDIATE
CUNEIFORM**

TIBIA

ACHILLES TENDON

TALUS

SINUS TARSI

CALCANEUS

LATERAL CUNEIFORM

SECOND METATARSAL

PLANTAR FASCIA



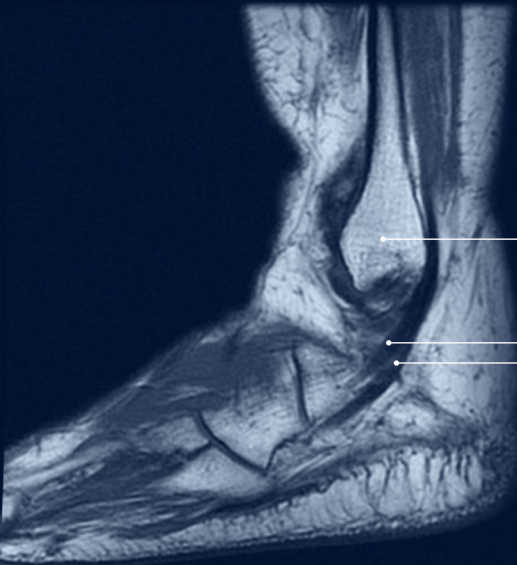

FIBULA (LATERAL MALLEOLUS)

PERONEUS BREVIS TENDON

PERONEUS LONGUS TENDON